

# Perinatallethal Osteogenesis Imperfecta Type II A with white sclerae:A Case Report

Dr. Rinku Saini<sup>1</sup>, Dr. R. N. Sehra<sup>2</sup>, Dr. Lovesh Saini<sup>3\*</sup>, Dr. Priti Saini<sup>4</sup>

<sup>1</sup>Assistant Professor, Department of Pediatric Medicine, S.M.S Medical College, Jaipur(Rajasthan)India

<sup>2</sup>Professor, Incharge NICU, Mahila Chikitsalaya, S.M.S Medical College, Jaipur(Rajasthan)India

<sup>3</sup>Senior Demonstrator, Department of Preventive and Social Medicine, SMS Medical College, Jaipur(Rajasthan)India

<sup>4</sup>Assistant Professor, Department of Pathology, SMS Medical College, Jaipur(Rajasthan)

**Abstract**— *Osteogenesis Imperfecta is a genetic connective tissue disorder. It has clinically heterogeneous four types. Type 2 is the most severe and perinatally lethal form having small thorax, curved limbs and blue/gray sclerae. It is further subclassified into 3 types. A baby with sign and symptoms with macrocephaly, retrognathia, low set ears, widely placed eyes with white sclerae, complete cleft palate, narrow chest, curved and shortened limbs, B/L CTEV, left undescended testis with hypospadiasis was reported. This rare case was thoroughly examined and investigated which came out to a case of 'Osteogenesis Imperfecta type 2 A' having white sclerae. So case having such symptoms were should be investigated for Osteogenesis Imperfecta.*

**Keywords:** *Osteogenesis Imperfecta Type 2, White Sclerae, Genetic disorder, Perinatally lethal condition.*

## I. INTRODUCTION

Osteogenesis Imperfecta (OI), is a rare inherited bone disease. It is the most common genetic cause of osteoporosis, a generalized disorder of connective tissue.<sup>1</sup>

It can be identified in perinatal period. Its spectrum is extremely broad varying from mild to lethal forms. In the perinatal period. Its cause being structural or quantitative defect in type I collagen.<sup>2</sup>

It is classified mainly into 4 types i.e. Type I –Type IV according to Silence classification based on the varying phenotypic features.<sup>3</sup> Type I is the common mild form, type II is the perinatal lethal form, type III is a severe form and type IV is a moderately severe form.<sup>4,5</sup>

Osteogenesisimperfecta type II is the most severe form leading to inutero or perinatal death and has been subclassified into groups i.e. group A, B and C on the basis of radiological features.<sup>6</sup> Cases of perinatally lethal forms of OI have already been reported in the past.<sup>7,8,9</sup>

At birth, infants with OI type II A have very short and curved limbs, long bone fractures, small chest and soft skull, sclerae are usually blue or gray.<sup>4,5,6,7,8</sup>

This rare case of OI type II A who was having all the characteristic features for its type<sup>4,5</sup> but differed in having white sclerae was reported.

## II. METHODOLOGY

A rare case of OI type II A who was having all the characteristic features for its type but differed in having white sclerae was admitted in NICU, Mahila Chikitsalaya, SMS Medical College, Jaipur (Rajasthan) India. So case study was done thoroughly and case report was prepared to publish this rare case.

### III. CASE REPORT

A late preterm (34-36 wks) appropriate for gestational age male baby with birth weight of 2.2 kg was born to a second gravida mother by LSCS. Indication for LSCS was restricted fetal movements with oligohydramnios. There was no consanguinity, no family history of OI.

Pregnancy was uneventful. Antenatal ultrasound examination done in first trimester which was suggestive of poly hydramnios and skeletal dysplasia. A second ultrasound done in third trimester which was suggestive of oligohydramnios. Index case was second in birth order. Previous one was an abortion in first trimester. There was a history of leaking per vaginuum for about 24 hours but there was no history of fever.

At birth, baby had a good cry; Apgar at '1' being 6/10 but baby had respiratory distress for which he was admitted in NICU.

Postnatal examination showed macrocephaly, retrognathia, low set ears, widely placed eyes with white sclerae, complete cleft palate, narrow chest, curved and shortened limbs, B/L CTEV, left undescended testis with hypospadiasis. (Figure 1)

Postnatal bone radiographs showed hypomineralization, scoliosis, narrow thorax, multiple beaded ribs, long bone fractures and wormian bones in skull. Among other routine investigations done, CBC, CRP, RFTS, LFTS were within normal limits. (Figure 2)

**Figure 1**

**Infant with Osteogenesis Imperfecta Type II A**



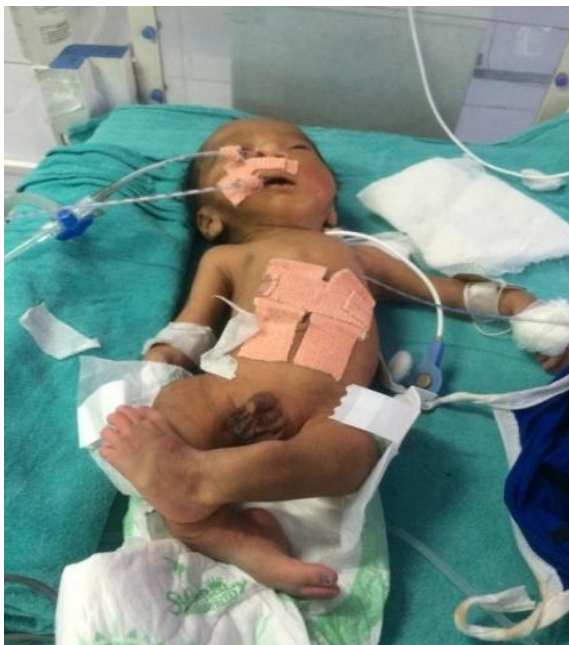

**Figure 1**

**Bone demineralization, scoliosis, crumpled appearance of all long bones, beaded ribs**



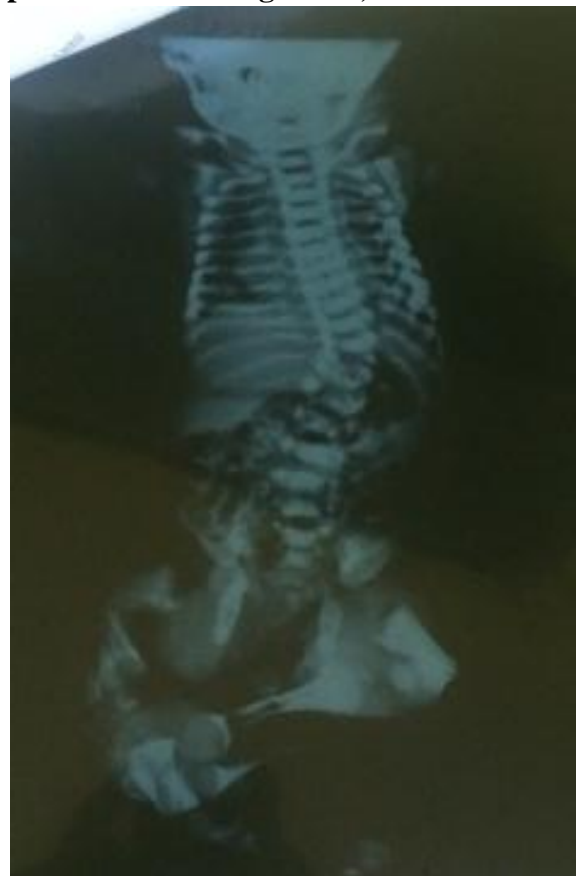

Based on the characteristic clinical features and radiographs, a diagnosis of osteogenesis imperfecta type II A was made.

Baby initially was taken on Continuous Positive Airway Pressure (CPAP), Intravenous fluids and antibiotics. But he got deteriorated on day 3 of life (LD3), so was taken on ventilator with other supportive measures. But baby expired on day 7 of life (LD7) due to respiratory failure secondary to pulmonary hypoplasia.

#### IV. DISCUSSION

Osteogenesis Imperfecta is a genetically determined disorder of the connective tissues.<sup>1</sup> A variety of biochemical defects in type I procollagen resulting in disruption of triple helical conformation are responsible for the clinical features.<sup>2</sup> The major phenotypic features include bone fragility, dentinogenesis imperfecta, blue sclerae, deafness and ligament laxity.<sup>1,2</sup>

Some cases are autosomal recessive but many are new dominant mutations. Autosomal dominant forms of OI occur equally in all racial and ethnic groups, whereas recessive forms occur predominantly in ethnic groups with consanguineous marriages.<sup>1,2</sup>

It is clinically heterogeneous with mild, moderate, severe and lethal phenotypes, classified into main four types (I-IV) according to Silience classification.<sup>3</sup>

Babies are classified as having OI – type II if they die in the perinatal period.<sup>4,5</sup> The radiographic appearances are used to subclassify OI – type II into group A to C or group I to IV according to Silience subclassification.<sup>6</sup>

In type II A OI, the babies are mostly small for gestation, have a hypoplastic face with micrognathia and deep blue- gray sclera, a large calvarium, chest being small and protuberant abdomen, limbs are short and bowed. One or more limbs are held in a severely deformed position.<sup>7,8,9,10</sup>

Radiographs show generalized osteopenia, long bones have a beaded appearance due to thin and crumpled cortex. There is generalized platyspondyly. Skull has numerous wormian bones. Such babies normally die at birth or are stillborn.

In type II B, ribs being less affected, respiratory distress are less and babies may survive. Other features being similar to type II A. And in type II C, babies are very small having severe osteopenia and numerous fractures. It is the least common subtype and such babies hardly survive.

This present case justifies for its type as it had most of the characteristic clinical and radiological features reported in literature.<sup>6,7,8,9</sup> A distinctive feature was the presence of white sclerae in place of blue/ grey sclerae. Cases of OI type II A reported in past have mentioned blue/gray sclera as an ocular feature<sup>6,7,8,9,10</sup> and it is difficult to find case reports of type II OI with white sclerae.

As OI type II is very lethal and such cases hardly survive might be a reason that such minor variations were not noticed and reported.

#### V. CONCLUSION

A baby with sign and symptoms with macrocephaly, retrognathia, low set ears, widely placed eyes with white sclerae, complete cleft palate, narrow chest, curved and shortened limbs, B/L CTEV, left undescended testis with hypospadiasis should be investigated for Osteogenesis Imperfecta. As in this

cases which were investigated radiologically and found cases Osteogenesis Imperfecta type II A.

### CONFLICT OF INTEREST

None declared till now.

### REFERENCES

- [1] Prockop DJ, Chu ML, De Wet W. Mutations in Osteogenesis imperfecta leading to the synthesis of abnormal type I procollagens. *Ann N Y Acad Sci.* 1985; 460:289-97.
- [2] Shapiro JR, Burn VE, Chipman SD, Jacobs JB, Schloo B, Reid L, Larsen N and Louis F. Pulmonary hypoplasia and osteogenesis imperfecta type 2 with defective synthesis of alpha(1) procollagen. *Bone* 1989;10(3);165-71
- [3] Silience DO, Senn A, Danks DM. Genetic heterogeneity in Osteogenesis imperfecta. *J Med Genet* 1979;16:101-16
- [4] Preeti Singh and Anju Seth. Osteogenesis Imperfecta-A tale of 50 years. *Indian Pediatr* 2015;52:1073-74
- [5] Van Dijk FS, Silience DO. Osteogenesis imperfecta: Clinical diagnosis, nomenclature and severity assessment. *Am J Med Genet Part A.* 2014;164A:1470-81
- [6] WG Cole, R Dagleish . Perinatal lethal OI. *J Med Genet* 1995;32:284-89
- [7] Ayadi ID, Hamida EB, Rebeh RB, Chaovachi S, Marrakchi Z. Perinatal lethal type 2 osteogenesis imperfecta-a case report. *Pan Afr Med J* 2015 May; 21:11.
- [8] Moyon G, N Kova JL, Ponqui M, Mafonta AM, Nzinoula S. Lethal Osteogenesis imperfecta in a Congolese newborn infant. *Arch Fr Pediatr* 1993 Dec;50(10):891-3
- [9] Parisi G, Chiarelli A, D'Alonzo L, Amato. Osteogenesis imperfecta: Description of a clinical case of lethal type and elements of differential diagnosis. *Pediatr Med Chir.* 1990 May-Jun;12(3):299-302
- [10] Van der Harten HJ, Brons JT, Dijkstrka PF, Meijer CJ, Van Geijn HP, Arts NF, Njermeijer MF. Perinatal lethal osteogenesis imperfecta: radiologic & pathologic evaluation of seven prenatally diagnosed cases. *Pediatr Pathol.* 1988.